



This is an enhanced PDF from The Journal of Bone and Joint Surgery The PDF of the article you requested follows this cover page.

Self-Assessed Outcome at Two to Four Years After Shoulder Hemiarthroplasty with Concentric Glenoid Reaming

Joseph R. Lynch, Amy K. Franta, William H. Montgomery, Jr, Tim R. Lenters, Doug Mounce and Frederick A. Matsen, III *J Bone Joint Surg Am.* 2007;89:1284-1292. doi:10.2106/JBJS.E.00942

This information is current as of November 7, 2008		
Supplementary material	Commentary and Perspective, data tables, additional images, video clips and/or translated abstracts are available for this article. This information can be accessed at http://www.ejbjs.org/cgi/content/full/89/6/1284/DC1	
Reprints and Permissions	Click here to order reprints or request permission to use material from this article, or locate the article citation on jbjs.org and click on the [Reprints and Permissions] link.	
Publisher Information	The Journal of Bone and Joint Surgery 20 Pickering Street, Needham, MA 02492-3157 www.jbjs.org	

Self-Assessed Outcome at Two to Four Years After Shoulder Hemiarthroplasty with Concentric Glenoid Reaming

By Joseph R. Lynch, MD, Amy K. Franta, MD, William H. Montgomery Jr, MD, MPH, Tim R. Lenters, MD, Doug Mounce, and Frederick A. Matsen III, MD

Investigation performed at the Department of Orthopaedics and Sports Medicine, University of Washington, Seattle, Washington

Background: Active and young individuals with glenohumeral arthritis who are treated with total glenohumeral arthroplasty are at risk for loosening or wear of the prosthetic glenoid component. This study tests the hypothesis that patients with severe glenohumeral arthritis have improvement in self-assessed shoulder comfort and function at two to four years after treatment with the combination of humeral hemiarthroplasty and concentric glenoid reaming without tissue or prosthetic component interposition.

Methods: Thirty-seven consecutive patients (thirty-eight shoulders), with a mean age of fifty-seven years, who were managed by one surgeon were enrolled in this prospective study. The procedure consisted of an uncemented humeral hemiarthroplasty combined with reaming of the glenoid to a diameter 2 mm larger than that of the prosthetic humeral head. The duration of follow-up ranged from two to four years (average, 2.7 years) for thirty-five shoulders. Self-assessed comfort and function was documented with use of the Simple Shoulder Test, and radiographs were evaluated.

Results: Thirty-two shoulders demonstrated improved comfort and function according to patient self-assessment, one demonstrated no change, and two had worse function following the procedure. The total number of Simple Shoulder Test functions that could be performed increased from 4.7 (of a possible 12.0) before surgery to 9.4 at the time of the final follow-up. The patients demonstrated significant improvement in ten of the twelve individual functions of the Simple Shoulder Test (p < 0.022 to p < 0.00001). With the numbers studied, gender, diagnosis, age, glenoid wear, and preoperative glenoid erosion did not significantly affect final shoulder function or overall improvement. The range of motion was significantly improved for all individuals (p < 0.00001). Radiographically, twenty-two patients had a joint space between the glenoid bone and the humeral prosthesis at the time of final follow-up. These shoulders had significantly better function than those without a preserved joint space (p < 0.017). There were no surgical complications and no revisions to total shoulder arthroplasty.

Conclusions: At a minimum follow-up of two years, a selected series of patients who had humeral hemiarthroplasty with concentric glenoid reaming for the treatment of glenohumeral arthritis showed significant improvement in self-assessed shoulder comfort and function. Further study, however, is needed before routine application of this procedure can be recommended.

Level of Evidence: Therapeutic Level IV. See Instructions to Authors for a complete description of levels of evidence.

Disclosure: The authors did not receive any outside funding or grants in support of their research for or preparation of this work. One or more of the authors, or a member of his or her immediate family, received, in any one year, payments or other benefits in excess of \$10,000 or a commitment or agreement to provide such benefits from a commercial entity (DePuy endowed chair). No commercial entity paid or directed, or agreed to pay or direct, any benefits to any research fund, foundation, division, center, clinical practice, or other charitable or nonprofit organization with which the authors, or a member of their immediate families, are affiliated or associated.

espite advances in implant technology and surgical technique, the long-term results of total glenohumeral arthroplasty can be compromised by delayed loosening of the glenoid component, fragmentation, wear, and instability¹⁻¹³. The risk of prosthetic failure continues for the duration of the life of the patient after total shoulder arthroplasty¹⁴. Surgical revision after glenoid component failure is often challenging and may be unsuccessful because of scarring and irreversible glenoid bone loss^{1,7,12,15-24}. On the other hand, humeral hemiarthroplasty alone has been shown to yield inferior functional results when the glenoid surface is compromised²⁵. Earlier studies on hip and knee arthroplasty have provided encouraging evidence that reamed bone articulating with a convex metal prosthesis can remodel to a functional and durable arthroplasty concavity, sometimes lasting over four decades²⁶⁻³⁴. Notably, the majority of so-called mold arthroplasty failures of the hip were on the femoral side and not on the acetabular side of the articulation³⁵⁻³⁸. An analysis of pelvic specimens retrieved post mortem revealed that the concave acetabular joint surface was often covered with a smooth regenerated surface and had reestablished homogeneous and stable subsurface bone³⁸. Moreover, the tissue covering the acetabular concavity was found to resemble dermis and meniscus in terms of glycosaminoglycan content³⁹.

We previously explored the ability of a reamed mammalian glenoid to undergo molded healing while in contact with a metal humeral prosthesis⁴⁰. In a canine model with use of a metal humeral hemiarthroplasty, we demonstrated that reamed glenoid bone became completely covered with conforming, living, and securely attached fibrocartilaginous tissue at twenty-six weeks after surgery. The bone beneath this regenerated biological joint surface was uniform in structure and density, suggesting an even distribution of the load applied by the prosthetic humeral head⁴⁰. We subsequently defined a reproducible technique applicable to human shoulders that involves spherically reaming the glenoid subchondral bone to a concavity concentric with the humeral head prosthesis⁴¹⁻⁴³. We initiated a prospective clinical study of this technique-humeral hemiarthroplasty combined with concentric glenoid reaming-to test the hypothesis that this approach to shoulder arthroplasty can significantly improve the comfort and function of arthritic shoulders as indicated by the primary outcome variable of patient self-assessment with use of the Simple Shoulder Test (SST).

SELF-ASSESSED OUTCOME AT TWO TO FOUR YEARS AFTER SHOULDER HEMIARTHROPLASTY WITH CONCENTRIC GLENOID REAMING

TABLE I Demographic Characteristics o Patients	f the Thirty-Four
No. of shoulders	35
Age* (yr)	57 ± 9.8 (35-80)
Gender	
Men†	31 (91%)
Women	3 (9%)
Side (no. of shoulders)	
Right	18 (51%)
Left	17 (49%)
No. of shoulders with history of surgery	13 (37%)
*The values are given as the mean and the si the range in parentheses. †One man had bila	,

Materials and Methods

 \mathbf{B}_{a} consecutive series of thirty-eight humeral hemiarthroplasties combined with concentric glenoid reaming in thirtyseven patients who met the selection criteria detailed below (Fig. 1). All patients provided informed consent. The operations, postoperative follow-up, and rehabilitation were carried out and coordinated by an individual surgeon (F.A.M.), and the study was performed with the approval of our institutional human subjects review committee^{41,43}. Two patients (two shoulders) were lost to follow-up. One additional patient (one shoulder) was contacted but declined to provide further follow-up information for personal reasons having to do with his insurance claim. These three individuals were excluded from the final analysis. Thirty-four patients (thirtyfive shoulders; 92%) were followed for a mean (and standard deviation) of 2.7 \pm 0.5 years (range, two to four years). The demographic characteristics of the study population are summarized in Table I.

The patients documented their shoulder function preoperatively and postoperatively using the SST, a standardized questionnaire assessing twelve shoulder functions (for a maximum score of 12). This self-administered questionnaire has been demonstrated to have discriminate and construct validity, to be reproducible, and to be responsive to changes in

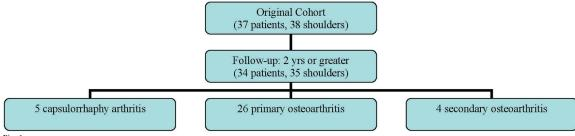

Fig. 1

A prospective cohort study consisting of a consecutive series of patients treated with humeral hemiarthroplasty and concentric glenoid reaming between December 2000 and February 2003.

SELF-ASSESSED OUTCOME AT TWO TO FOUR YEARS AFTER SHOULDER HEMIARTHROPLASTY WITH CONCENTRIC GLENOID REAMING

shoulder function resulting from therapeutic interventions⁴⁴⁻⁵⁵. Clinical evaluations, including range of motion and radiographic data, were recorded for the initial and most recent follow-up visits.

Patient Selection

Patients were offered humeral hemiarthroplasty and concentric glenoid reaming if they met each of the following conditions: (1) they had substantial functional compromise of the shoulder attributable to glenohumeral degenerative joint disease; (2) they were either under sixty-five years of age or had activity expectations that included work or recreation involving impact, heavy loads, or prolonged physical activity; (3) they had no previous shoulder arthroplasty; (4) no inflammatory arthropathy; (5) no evidence of infection; (6) they did not smoke or use major narcotic or chronic steroid medication; (7) they were well motivated; (8) they accepted the possibility that the outcome might not be as rapid and as comfortable as with a total shoulder arthroplasty; (9) they accepted the risk that the procedure might need to be converted to a total shoulder arthroplasty if the outcome was unsatisfactory; (10) they had no major comorbidities, such as cardiac, renal, hepatic, pulmonary, metabolic, and emotional conditions; and (11) they had sufficient glenoid bone stock, rotator cuff function, and stability, in the judgment of the surgeon, to allow for a successful procedure. The final decision was made by the patient who, after personal discussion with the surgeon, balanced the established outcomes of hemiarthroplasty and total shoulder arthroplasty by the same surgeon^{25,47,50,56-59} against his or her desire to avoid the risks of delayed failure of the glenoid component.

Radiographic Data

Adequate preoperative, postoperative, and follow-up radiographs were available for thirty-four (97%) of the thirty-five shoulders. One patient, who was living outside the continental United States, received follow-up care from a local surgeon who was unable to provide radiographic data concerning the patient. Routine follow-up radiographs included an anteroposterior radiograph and an axillary lateral radiograph, and these were evaluated by four observers (J.R.L., A.K.F., T.R.L., and W.H.M Jr.). A consensus among the reviewers was reached on the presence of each of the following radiographic characteristics: medial glenoid erosion, eccentric glenoid wear, loss of the joint space, postoperative progression of medial glenoid erosion or eccentric glenoid wear, subchondral sclerosis, regenerated joint space, humeral component loosening, and humeral component register. Register refers to the relationship between the humeral articular surface and the glenoid. Proper register is said to occur when the humeral articular surface seats fully in the glenoid both with the arm in adduction and in 45° of abduction.

Operative Technique

With the patient under adequate anesthesia with muscle relaxation and placed in a low beach-chair position, a straight skin incision is made over the deltopectoral groove. Adhesions in the humeroscapular motion interface are released bluntly from the axillary nerve medially, beneath the coracoacromial arch to the axillary nerve laterally. The subscapularis is incised sharply from its insertion onto the lesser tuberosity, preserving the maximal possible length of the tendon. A complete release of the subscapularis tendon is then performed.

The medullary canal of the proximal part of the humerus is entered with a high-speed burr at the anteroposterior midpoint of the humeral head just medial to the rotator cuff insertion and posterior to the bicipital groove. Progressively larger humeral reamers are introduced into the medullary canal through this hole until endosteal cortical contact is achieved. The humeral head is resected at 45° with the long axis of the reamer and in 30° of retroversion, while the rotator cuff insertion is protected. The canal is subsequently broached to receive the trial prosthesis.

The glenoid is then exposed, and the anterior capsule is released from the glenoid labrum preserving the glenoid attachment of the labrum and its contribution to the glenoid concavity. The inferior glenohumeral ligament complex is preserved if there is posterior glenoid wear or posterior humeral subluxation; otherwise, the release is continued around the glenoid in an extralabral fashion. Any remaining cartilage and marginal osteophytes are then removed from the glenoid. A starting hole is then made at the center of the glenoid face with use of a small burr. A 6-mm hole is made along this centerline starting at the burred center point to receive the nub of the reamer.

A spherical reamer is selected with a diameter of curvature that is 2 mm larger than the planned prosthetic humeral head. Placing the nub of the reamer into the central glenoid drill-hole ensures concentric reaming around the glenoid centerline^{41,42}. Reaming is conservative, preserving as much bone stock as possible. It is continued only until a concentric spherical surface is achieved across the entire face of the glenoid. If the glenoid is biconcave with substantial posterior erosion, the crest between the two concavities is removed with a burr and the glenoid is then reamed in slightly more retroversion until a single concavity is achieved.

Trial humeral heads of different heights are then used to identify the implant that provides the desired kinematics (40° of external rotation, 50% posterior translation with a posteriorly directed translational force, and 60° of internal rotation with the arm in 90° of abduction). If necessary, bone is resected to ensure clearance between the adducted humerus and the inferior aspect of the glenoid. The head and body parts of the humeral trial component are assembled and inserted down the shaft to the depth that provides proper register such that the humeral articular surface is precisely centered in the reamed glenoid. Achieving proper register is critical because the margins of the reamed glenoid are not as forgiving as those of a prosthetic glenoid component. Once ideal prosthetic geometry and position are determined, six holes are drilled in the anterior aspect of the humeral neck near the cut surface and number-2 braided nonabsorbable sutures are

1287

The Journal of Bone & Joint Surgery - jbjs.org Volume 89-A - Number 6 - June 2007 Self-Assessed Outcome at Two to Four Years After Shoulder Hemiarthroplasty with Concentric Glenoid Reaming

TABLE II Comparison of Self-Assessed Outcome After Humeral Hemiarthroplasty with Concentric Glenoid Reaming and Outcome After Total Shoulder Arthroplasty Performed by the Same Surgeon at the Same Institution

Characteristic/Function	Total Shoulder Arthroplasty* (n = 102)	Humeral Hemiarthroplasty and Concentric Glenoid Reaming (n = 35)
Gender		
Men	82 (80%)	32 (91%)
Women	20 (20%)	3 (9%)
Duration of follow-up (yr)	2.5 to 5	2 to 4
Age† (yr)	64 ± 10	57 ± 9.8
Shoulder function according to Simple Shoulder Test† (SST)		
Preoperative function (ISST)	4.2 ± 2.6	4.7 ± 2.4
Final function (FSST)	9.3 ± 3.1	9.4 ± 2.6
Change in function (DSST)	+ 5.1	+4.7
Significance of change (p value)	<0.0001	<0.00001
Shoulders with improved function following intervention according to patient	96 (94%)	33 (94%)
Shoulders with worse function following intervention according to patient	6 (6%)	2 (6%)
Likelihood of regaining a lost function	73% (582/797)	71% (181/256)
Likelihood of losing a function that was present before surgery	6% (26/427)	10% (17/164)
Significant improvement in shoulder function at time of final follow-up‡		
Able to place arm comfortably at side	Yes	Yes
Able to sleep comfortably	Yes	Yes
Able to tuck in back of shirt	Yes	Yes
Able to place hand behind head	Yes	Yes
Able to place coin at shoulder level	Yes	Yes
Able to lift 1 lb (0.5 kg) to shoulder level	Yes	Yes
Able to lift 8 lb (3.6 kg) to shoulder level	Yes	Yes
Able to carry 20 lb (9 kg) at side	Yes	No
Able to toss softball 20 yd (18.3 m) underhand	No	No
Able to toss softball 20 yd (18.3 m) overhand	Yes	Yes
Able to wash back of contralateral shoulder	Yes	Yes
Able to work full-time in regular job	Yes	Yes

*The data on the results of total shoulder arthroplasty are from a study by Fehringer et al.⁴⁷. ⁺The values are given as the mean and the standard deviation. [‡]P < 0.01 for all improvements in the study by Fehringer et al., and p < 0.022 to p < 0.00001 for the improvements in the present study.

passed through the holes for later reattachment of the subscapularis. Cancellous autograft harvested from the resected humeral head is then impacted in the medullary canal of the humerus until a snug press-fit of the prosthesis is achieved^{60,61}. The definitive humeral component (Global; DePuy, Warsaw, Indiana) is assembled and inserted. Clearance between the medial aspect of the humerus and the inferior part of the glenoid, component register, glenohumeral mobility, and stability are then verified. If there is a tendency for posterior subluxation when the humerus is flexed, a rotator interval closure is performed. The subscapularis is then repaired to the lesser tuberosity with use of the previously placed nonabsorbable sutures, and the wound is closed in layers over a drain.

Postoperatively, the involved arm is placed into a continuous passive motion machine in the recovery room so that the arm is slowly moved from internal rotation and adduction at the side to neutral rotation and 90° of flexion five times per minute. On the first postoperative day, the patient is instructed in assisted flexion to 140° and assisted external rotation to 20°. These exercises are performed five times a day by the patient with frequent checks by a physical therapist. External rotation isometric strengthening is also instituted while

Self-Assessed Outcome at Two to Four Years After Shoulder Hemiarthroplasty with Concentric Glenoid Reaming

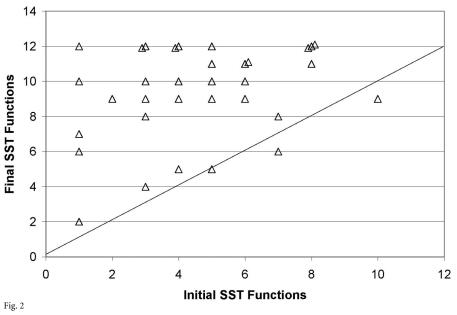

The distribution of the patients with respect to initial shoulder function (ISST) and final shoulder function (FSST) as measured by the Simple Shoulder Test (SST). The line of identity (ISST = FSST) is shown. The individuals above the line demonstrated improvement in self-assessed shoulder function at the time of the final follow-up. The individuals on or below the line demonstrated no change or had worse self-assessed shoulder function.

the patient is in the hospital. Patients are discharged when they can comfortably demonstrate independence with this postoperative exercise regimen. The rehabilitation for the first six weeks is focused on maintaining glenohumeral flexibility through comfortable passive and active-assisted exercises. Supervised outpatient physical therapy is used as necessary to ensure maintenance of range of motion. Patients are restricted from lifting >1 lb (0.45 kg) with the involved extremity for six weeks after surgery. Additionally, patients are asked to avoid anti-inflammatory medications for six weeks following this procedure out of concern that these medications may impair the healing response. Formal rotator-cuff-strengthening against resistance is withheld until twelve weeks postoperatively to ensure secure healing of the subscapularis repair and early healing of the glenoid surface. Patients are encouraged to transition back into their recreational activities and other physical demands as long as such activities are comfortable and as long as they can maintain shoulder range of motion. No other limits are placed on their activities.

In this series of patients, anterior capsular releases were performed in all shoulders. Inferior and posterior capsular releases were performed on the fourteen shoulders without posterior glenoid wear. The twenty-one shoulders with posterior glenoid wear had only anterior capsular releases.

Data Analysis

The effectiveness of the procedure in restoring comfort and function of the shoulder was determined in a manner identical to that in our previous study, in which we used the SST as the primary outcome variable⁴⁷. The self-assessed function at the time of final follow-up was recorded as the final SST (FSST). The difference in the SST (DSST) was the difference between the FSST and the initial SST (ISST) obtained preoperatively. Similarly, the change in the ability to perform each individual function of the SST was also determined. Preoperative range of motion and radiographic data were recorded for each patient and were compared with similar data recorded at the time of final follow-up. In addition, associations between preoperative and postoperative radiographic characteristics were evaluated with regard to the self-assessed outcome. The Student t test was performed on paired and unpaired continuous data. The McNemar chi-square test for paired observations was used to evaluate changes in individual shoulder functions⁶². Outcome measures were compared with the previously reported⁴⁷ functional results of patients treated with total shoulder arthroplasty by the same surgeon.

Results

The average initial self-assessed shoulder function (ISST) (and standard deviation) was 4.7 ± 2.4 of a possible twelve functions (Table II). At the time of final follow-up, self-assessed shoulder function (FSST) averaged 9.4 ± 2.6 , representing a positive change (positive DSST) in shoulder function and comfort of 4.7 ± 2.9 (p < 0.00001). A table in the Appendix presents a summary of ISST, FSST, and DSST results distributed by age, diagnosis, and gender. Of the twelve individual SST functions, significant improvement (p < 0.022 to p < 0.00001) was demonstrated in ten: the ability to place the

1288

SELF-ASSESSED OUTCOME AT TWO TO FOUR YEARS AFTER SHOULDER HEMIARTHROPLASTY WITH CONCENTRIC GLENOID REAMING

arm comfortably at the side, to sleep comfortably, to tuck in back of shirt, to place the hand behind the head, to lift a coin, to lift 1 lb (0.5 kg), or to lift 8 lb (3.6 kg) to shoulder level, to throw overhand, to wash the back of the contralateral shoulder, and to work full time (see Appendix).

Among the thirty-five shoulders, there were a total of 420 potential shoulder functions (twelve each for thirty-five shoulders). Of the 256 shoulder functions that were absent for thirty-five shoulders preoperatively, 181 were regained. The overall likelihood of regaining a lost function was 71% (181/256). Similarly, of the 164 shoulder functions that were present preoperatively, seventeen were lost after surgery, making the overall likelihood of losing a function 10% (17/ 164). Two shoulders had a decrease in the total number of shoulder functions that could be performed (a negative DSST), and one shoulder demonstrated no change (ISST =FSST; Fig. 2). Preoperatively, the forward elevation and external rotation were a mean (and standard deviation) of $60^{\circ} \pm$ 45° and $14^{\circ} \pm 19^{\circ}$, respectively. These motions improved significantly (p < 0.00001) to a mean of 138° ± 19° of forward elevation and a mean of $42^{\circ} \pm 19^{\circ}$ of external rotation at the

time of final follow-up. These data are similar to the outcomes reported previously for total shoulder arthroplasty performed by the same surgeon⁴².

The mean ISST was significantly worse for women (1.6) than for men (5.0) (p < 0.02). Similarly, patients with osteoarthritis resulting from a previous operation or injury demonstrated worse preoperative shoulder function (1.8) compared with those with primary osteoarthritis (4.7) (p < 0.01). With the numbers studied, the final shoulder function (FSST) and the change in shoulder function (DSST) were not significantly affected by age, gender, diagnosis, and the presence or absence of medial glenoid erosion, eccentric glenoid wear, or glenohumeral joint space on preoperative radiographs (see Appendix). Lastly, shoulder function at the time of the final followup was not different for shoulders that had previous surgery in comparison with those that had no previous surgery (9.4 for both groups).

Preoperatively, radiographs showed that twenty-six shoulders (74%) had complete absence of a glenohumeral joint space, twenty-one shoulders (60%) had eccentric glenoid wear, and twelve shoulders (34%) had medial glenoid

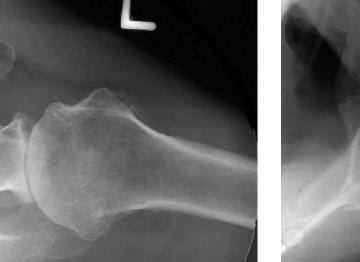

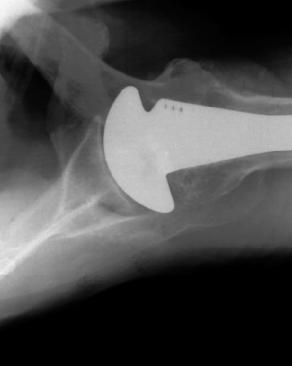

Fig. 3-A

Fig. 3-B

Figs. 3-A and 3-B A sixty-four-year-old man with osteoarthritis of the left shoulder that was treated with humeral hemiarthroplasty and concentric glenoid reaming. **Fig. 3-A** Preoperative axillary radiograph demonstrates severe osteoarthritis and an eccentric glenoid with posteriorly directed glenoid wear. Preoperatively, this patient scored 8.0 of a possible 12.0 positive responses on the initial Simple Shoulder Test (ISST). **Fig. 3-B** A follow-up axillary radiograph, made three years postoperatively, demonstrates a definite lucency between the metal humeral prosthesis and the reamed glenoid bone, representing the regenerated joint surface. In addition, the glenoid surface is concentric without evidence of recurrent posterior glenoid wear. Self-assessed function as measured by the Simple Shoulder Test three years postoperatively was significantly improved (FSST = 11.0).

erosion. Among the twenty-one shoulders with an eccentrically worn glenoid, twenty had posterior glenoid wear. At the time of the final follow-up, radiographs showed that twenty-two shoulders had a definite lucency between the metal humeral prosthesis and the reamed glenoid bone (Figs. 3-A and 3-B). Self-assessed functional outcome at the time of final follow-up (FSST) was significantly greater for the individuals demonstrating a regenerated joint space compared with those who had no evidence of a regenerated joint space (10.1 and 8.2, respectively; p < 0.017). Patients with a concentric glenoid preoperatively demonstrated a greater improvement in self-assessed shoulder function (DSST) than did patients with an eccentric glenoid (5.7 and 4.0, respectively; p < 0.045). One shoulder had radiographic signs of humeral loosening, four demonstrated progressive medial glenoid erosion, and six demonstrated recurrent posterior glenoid wear. Radiographic results and their association with self-assessed functional outcome are shown in a table in the Appendix.

There were no surgical complications, no infections, and no episodes of instability. No shoulder in this series was revised to a total shoulder arthroplasty. One patient, however, underwent repeat concentric reaming of the glenoid eight months after the index procedure because of symptoms of persistent pain and stiffness. When presented with the alternatives, he did not wish to have a revision to a total shoulder arthroplasty but, rather, expressed a strong desire to have repeat capsular releases and repeat glenoid reaming. His overall shoulder function at fifty months after the original surgery and forty-one months after the repeat glenoid reaming was an FSST score of 12 of a possible 12.

Discussion

The present study is the first, as far as we know, to characterize the functional outcome of patients with severe glenohumeral arthritis who were managed with humeral hemiarthroplasty and concentric glenoid reaming. These results support the hypothesis that this technique can significantly improve the self-assessed comfort and function of patients at a minimum follow-up of two years. Overall, thirtytwo shoulders had improved, one was unchanged, two had become worse, and three were lost to follow-up.

The two shoulder functions in the SST that did not demonstrate significant improvement were: (1) the ability to carry 20 lb (9 kg) comfortably at the side and (2) the ability to toss a softball 20 yards (18 m) underhand. Only three patients (9%) felt that they could not carry 20 lb (9 kg) comfortably preoperatively. Two of these three patients felt comfortable performing this function at the time of final follow-up, and no patient lost this function postoperatively. Of the seventeen patients who felt they could not toss a softball 20 yards (18 m) underhand preoperatively, ten felt that they could perform this function comfortably at the time of final follow-up. These data are similar to the outcomes reported previously for a series of patients who had total shoulder arthroplasty performed by the same surgeon (Table II)⁴⁷.

Self-Assessed Outcome at Two to Four Years After Shoulder Hemiarthroplasty with Concentric Glenoid Reaming

Previously published work regarding shoulder arthroplasty has demonstrated relationships between preoperative demographic and/or radiographic characteristics and patient outcome. Specifically, investigators have found an association between posterior glenoid wear and poorer functional outcome following humeral hemiarthroplasty^{25,63-65}. In our series of patients treated with humeral hemiarthroplasty and concentric glenoid reaming, the final functional outcomes of shoulders with preoperative glenoid wear were not different from those without glenoid wear (9.2 and 9.6, respectively; p =0.36). However, the individuals with a concentric glenoid preoperatively demonstrated significantly greater improvement in the SST than those with an eccentric glenoid preoperatively (5.7 and 4.0, respectively; p = 0.045). In addition, the current analysis demonstrated better functional outcomes in individuals who at the time of final follow-up had a definite lucency radiographically between the metal humeral prosthesis and the reamed glenoid bone, suggesting that a potentially regenerated joint surface, which can be visualized radiographically, predicts improved results from this procedure.

Some investigators have found that a preoperative diagnosis of secondary osteoarthritis can negatively affect shoulder function after arthroplasty^{25,66-69}. Similarly, our patients with secondary osteoarthritis demonstrated significantly worse shoulder function preoperatively than did the patients with a diagnosis of primary osteoarthritis. Additionally, we found that women had significantly worse preoperative shoulder function than men. Despite these differences, patients from each of these groups appeared to demonstrate similar improvement in overall function at the time of final follow-up.

Sperling et al. provided what may be the longest duration of follow-up after shoulder arthroplasty^{67,68}. In their series of 114 shoulder arthroplasties followed for a period of twenty years, they noted that an age of less than fifty years and a history of shoulder surgery (as well as a preoperative diagnosis of secondary osteoarthritis) had a strong association with an unsatisfactory outcome and an increased risk for revision surgery. Hettrich et al. also found that a history of surgery was associated with poorer functional outcome²⁵. Among our patients treated with humeral hemiarthroplasty and concentric glenoid reaming, those with a history of shoulder surgery had outcomes identical to those without such a history (9.4 for both groups). Furthermore, in contrast to the report of Sperling et al., our results were not agedependent.

This study should be viewed in light of several limitations, including: (1) the relatively short length of follow-up (mean, 2.7 years), which prevented us from defining the longterm durability of the functional improvement; (2) the limitation of treatment to a single procedure without a concurrent comparison group, which prevented us from making a prospective comparison with traditional hemiarthroplasty or total shoulder arthroplasty; and (3) the inclusion of only data from a single surgeon, preventing us from determining the generalizability of the results.

Despite these limitations, we conclude that, with a minimum two-year follow-up in this selected series of patients with severely arthritic shoulders, humeral hemiarthroplasty combined with concentric glenoid reaming significantly improved the self-assessed comfort and function of the shoulder without subjecting the patients to the risks of glenoid component failure. Further study, however, is needed before routine application of this procedure can be recommended.

Appendix

Tables showing detailed patient demographic data, Simple Shoulder Test results, and radiographic results are available with the electronic versions of this article, on our web site at jbjs.org (go to the article citation and click on "Supplementary Material") and on our quarterly CD-ROM

1. Antuna SA, Sperling JW, Cofield RH, Rowland CM. Glenoid revision surgery after total shoulder arthroplasty. J Shoulder Elbow Surg. 2001;10:217-24.

2. Driessnack RP, Ferlic DC, Wiedel JD. Dissociation of the glenoid component in the Macnab/English total shoulder arthroplasty. J Arthroplasty. 1990;5:15-8.

3. Feldman AY, Bunker TD. Rotational dissociation of glenoid components in a total shoulder prosthesis: an indication that sagittal torque forces may be important in glenoid component design. J Shoulder Elbow Surg. 1999;8:279-80.

 Gunther SB, Graham J, Norris TR, Ries MD, Pruitt L. Retrieved glenoid components: a classification system for surface damage analysis. J Arthroplasty. 2002;17:95-100.

5. Hasan SS, Leith JM, Campbell B, Kapil R, Smith KL, Matsen FA 3rd. Characteristics of unsatisfactory shoulder arthroplasties. J Shoulder Elbow Surg. 2002; 11:431-41.

 Nagels J, Valstar JR, Stokdijk M, Rozing PM. Patterns of loosening of the glenoid component. J Bone Joint Surg Br. 2002;84:83-7.

7. Rockwood CA Jr, Wirth MA. Observation on retrieved Hylamer glenoids in shoulder arthroplasty: problems associated with sterilization by gamma irradiation in air. J Shoulder Elbow Surg. 2002;11:191-7.

8. Scarlat MM, Matsen FA 3rd. Observations on retrieved polyethylene glenoid components. J Arthroplasty. 2001;16:795-801.

9. Wallace AL, Walsh WR, Sonnabend DH. Dissociation of the glenoid component in cementless total shoulder arthroplasty. J Shoulder Elbow Surg. 1999;8:81-4.

 Weldon EJ 3rd, Scarlat MM, Lee SB, Matsen FA 3rd. Intrinsic stability of unused and retrieved polyethylene glenoid components. J Shoulder Elbow Surg. 2001;10:474-81.

11. Wirth MA, Korvick DL, Basamania CJ, Toro F, Aufedemorte TB, Rockwood CA Jr. Radiologic, mechanical, and histologic evaluation of 2 glenoid prosthesis designs in a canine model. J Shoulder Elbow Surg. 2001;10:140-8.

12. Lazarus MD, Jensen KL, Southworth C, Matsen FA 3rd. The radiographic evaluation of keeled and pegged glenoid component insertion. J Bone Joint Surg Am. 2002;84:1174-82.

13. Braman JP, Falicov A, Boorman R, Matsen FA 3rd. Alterations in surface geometry in retrieved polyethylene glenoid components. J Orthop Res. 2006; 24:1249-60.

14. Buckingham BP, Parsons IM 4th, Campbell B, Titelman RM, Smith KL, Matsen FA 3rd. Patient functional self-assessment in late glenoid component failure at three to eleven years after total shoulder arthroplasty. J Shoulder Elbow Surg. 2005;14:368-74.

15. Anglin C, Wyss UP, Nyffeler RW, Gerber C. Loosening performance of cemented glenoid prosthesis design pairs. Clin Biomech (Bristol, Avon). 2001; 16:144-50.

16. Franklin JL, Barrett WP, Jackins SE, Matsen FA 3rd. Glenoid loosening in total shoulder arthroplasty. Association with rotator cuff deficiency. J Arthroplasty. 1988;3:39-46.

17. Murphy LA, Prendergast PJ, Resch H. Structural analysis of an offset-keel design in glenoid component compared with a center-keel design. J Shoulder Elbow Surg. 2001;10:568-79. SELF-ASSESSED OUTCOME AT TWO TO FOUR YEARS AFTER SHOULDER HEMIARTHROPLASTY WITH CONCENTRIC GLENOID REAMING

(call our subscription department, at 781-449-9780, to order the CD-ROM).

Joseph R. Lynch, MD William H. Montgomery Jr, MD, MPH Tim R. Lenters, MD Doug Mounce Frederick A. Matsen III, MD Department of Orthopaedics and Sports Medicine, University of Washington Medical Center, 1959 N.E. Pacific Street, Box 356500, Seattle, WA 98195. E-mail address for F.A. Matsen III: matsen@u.washington.edu

Amy K. Franta, MD

Aspen Orthopaedic and Rehabilitation, 19475 West North Avenue, Suite 201, Brookfield, WI 53045

References

 Norris TR, Iannotti JP Functional outcome after shoulder arthroplasty for primary osteoarthritis: a multicenter study. J Shoulder Elbow Surg. 2002; 11:130-35.

19. Skirving AP Total shoulder arthroplasty—current problems and possible solutions. J Orthop Sci. 1999;4:42-53.

20. Sojbjerg JO, Frich LH, Johannsen HV, Sneppen O. Late results of total shoulder replacement in patients with rheumatoid arthritis. Clin Orthop Relat Res. 1999;366:39-45.

21. Sperling JW, Cofield RH. Revision total shoulder arthroplasty for the treatment of glenoid arthrosis. J Bone Joint Surg Am. 1998;80:860-7.

22. Sperling JW, Cofield RH, O'Driscoll SW, Torchia ME, Rowland CM. Radiographic assessment of ingrowth total shoulder arthroplasty. J Shoulder Elbow Surg. 2000;9:507-13.

23. Torchia ME, Cofield RH, Settergren CR. Total shoulder arthroplasty with the Neer prosthesis: long-term results. J Shoulder Elbow Surg. 1997;6:495-505.

24. Churchill RS, Boorman RS, Fehringer EV, Matsen FA 3rd. Glenoid cementing may generate sufficient heat to endanger the surrounding bone. Clin Orthop Relat Res. 2004;419:76-9.

25. Hettrich CM, Weldon EJ 3rd, Boorman RS, Parsons IM 4th, Matsen FA 3rd. Preoperative factors associated with improvements in shoulder function after humeral hemiarthroplasty. J Bone Joint Surg Am. 2004;86:1446-51.

26. Aufranc OE. Constructive hip surgery with the vitallium mold; a report on 1,000 cases of arthroplasty of the hip over a fifteen-year period. J Bone Joint Surg Am. 1957;39:237-48; passim.

27. Aufranc OE. The adaptability of vitallium mold arthroplasty to difficult hip problems. Clin Orthop Relat Res. 1969;66:31-5.

28. Bryan RS, Bickel WH. Vitallium mold arthroplasty and femoral prosthetic replacement in the surgical management of rheumatoid arthritis in the hip. Orthop Clin North Am. 1971;2:687-95.

29. Evarts CM, Kendrick JI. Cup arthroplasty. Orthop Clin North Am. 1971;2:93-111.

30. Mallory TH, Aufranc OE. Bilateral vitallium mold arthroplasty of the hip: 31year follow-up. JAMA. 1971;215:640.

31. McDonough JM, Brandfass WT, Stinchfield FE. Idiopathic osteo-arthritis of the hip. Comparison of the results of treatment by Austin Moore prosthesis and mold arthroplasty. J Bone Joint Surg Am. 1967;49:625-31.

32. Radcliffe SN, Geary NP. Forty-six-year survival of a Smith-Petersen mold arthroplasty. J Arthroplasty. 1997;12:584-5.

33. Smith-Petersen MN. Arthroplasty of the hip. A new method. J Bone Joint Surg. 1939;21:269-88.

34. Stinchfield FE, Chamberlin AC. Arthroplasty of the hip. J Bone Joint Surg Am. 1966;48:564-81.

35. Clouse ME, Aufranc OE, Weber AL. Roentgenologic and clinical evaluation of vitallium mold arthroplasty of the hip. Surg Gynecol Obstet. 1968;127: 1042-50.

36. D'Ambrosia RD, McClain EJ, Wissinger HA, Riggins RS. Resorption of the femoral head beneath the vitallium mold. Surg Forum. 1972;23:465-7.

37. Enneking WF, Singsen ET. Pathologic changes in the idiopathic painful cup arthroplasty. Clin Orthop Relat Res. 1974;101:236-53.

38. Milgram JW, Rana NA. Pathologic evaluation of the failed cup arthroplasty: a review of 32 cases. Clin Orthop Relat Res. 1981;158:158-79.

39. Coutts RD, Amiel D, Harwood FL, Bradley G, Akeson WH. Characterization of arthroplasty tissue after 14 years post-cup arthroplasty: a morphological and biochemical assessment. J Orthop Res. 1984;2:425-31.

40. Matsen FA 3rd, Clark JM, Titelman RM, Gibbs KM, Boorman RS, Deffenbaugh D, Korvick DL, Norman AG, Ott SM, Parsons IM 4th, Sidles JA. Healing of reamed glenoid bone articulating with a metal humeral hemiarthroplasty: a canine model. J Orthop Res. 2005;23:18-26.

41. Weldon EJ 3rd, Boorman RS, Parsons IM 4th, Matsen FA 3rd. "Ream and Run": the principles and procedures of non-prosthetic glenoid arthroplasty with prosthetic humeral hemiarthroplasty. Tech Shoulder Elbow Surg. 2004;5:76-89.

42. Weldon EJ 3rd, Boorman RS, Smith KL, Matsen FA 3rd. Optimizing the glenoid contribution to the stability of a humeral hemiarthroplasty without a prosthetic glenoid. J Bone Joint Surg Am. 2004;86:2022-9.

43. Matsen FA 3rd, Lippitt SB, De Bartolo SE, editors. Shoulder surgery: principles and procedures. Philadelphia: WB Saunders; 2004.

44. Beaton D, Richards RR. Assessing the reliability and responsiveness of 5 shoulder questionnaires. J Shoulder Elbow Surg. 1998;7:565-72.

45. Beaton DE, Richards RR. Measuring function of the shoulder. A cross-sectional comparison of five questionnaires, J. Bone Joint Surg Am. 1996;78:882-90.

46. Duckworth DG, Smith KL, Campbell B, Matsen FA 3rd. Self-assessment questionnaires document substantial variability in the clinical expression of rotator cuff tears. J Shoulder Elbow Surg. 1999;8:330-3.

47. Fehringer EV, Kopjar B, Boorman RS, Churchill RS, Smith KL, Matsen FA 3rd. Characterizing the functional improvement after total shoulder arthroplasty for osteoarthritis. J Bone Joint Surg Am. 2002;84:1349-53.

48. Lippitt SB, Harryman DT 2nd, Matsen FA 3rd. A practical tool for evaluating function: the Simple Shoulder Test. In: Matsen FA 3rd, Fu FH, Hawkins RJ, editors. The shoulder: a balance of mobility and stability. Rosemont, IL: American Academy of Orthopaedic Surgeons; 1993. p 501-18.

49. Matsen FA 3rd. Early effectiveness of shoulder arthroplasty for patients who have primary glenohumeral degenerative joint disease. J Bone Joint Surg Am. 1996;78:260-4.

50. Matsen FA 3rd, Antoniou J, Rozencwaig R, Campbell B, Smith KL. Correlates with comfort and function after total shoulder arthroplasty for degenerative joint disease. J Shoulder Elbow Surg. 2000;9:465-9.

51. Matsen FA 3rd, Ziegler DW, DeBartolo SE. Patient self-assessment of health status and function in glenohumeral degenerative joint disease. J Shoulder Elbow Surg. 1995;4:345-51.

52. Roddey TS, Olson SL, Cook KF, Gartsman GM, Hanten W. Comparison of the University of California-Los Angeles Shoulder Scale and the Simple Shoulder Test with the shoulder pain and disability index: single-administration reliability and validity. Phys Ther. 2000;80:759-68.

53. Rozencwaig R, van Noort A, Moskal MJ, Smith KL, Sidles JA, Matsen FA 3rd. The correlation of comorbidity with function of the shoulder and health status of Self-Assessed Outcome at Two to Four Years After Shoulder Hemiarthroplasty with Concentric Glenoid Reaming

patients who have glenohumeral degenerative joint disease. J Bone Joint Surg Am. 1998;80:1146-53.

54. Wallace AL, Phillips RL, MacDougal GA, Walsh WR, Sonnabend DH. Resurfacing of the glenoid in total shoulder arthroplasty. A comparison, at a mean of five years, of prostheses inserted with and without cement. J Bone Joint Surg Am. 1999;81:510-8.

55. Wretenberg PF, Wallensten R. The Kessel total shoulder arthroplasty. A 13to 16-year retrospective followup. Clin Orthop Relat Res. 1999;365:100-3.

56. Boorman RS, Kopjar B, Fehringer E, Churchill RS, Smith K, Matsen FA 3rd. The effect of total shoulder arthroplasty on self-assessed health status is comparable to that of total hip arthroplasty and coronary artery bypass grafting. J Shoulder Elbow Surg. 2003;12:158-63.

57. Churchill RS, Kopjar B, Fehringer EV, Boorman RS, Matsen FA 3rd. Humeral component modularity may not be an important factor in the outcome of shoulder arthroplasty for glenohumeral osteoarthritis. Am J Orthop. 2005;34:173-6.

58. Goldberg BA, Smith K, Jackins S, Campbell B, Matsen FA 3rd. The magnitude and durability of functional improvement after total shoulder arthroplasty for degenerative joint disease. J Shoulder Elbow Surg. 2001;10:464-9.

59. Parsons IM 4th, Campbell B, Titelman RM, Smith KL, Matsen FA 3rd. Characterizing the effect of diagnosis on presenting deficits and outcomes after total shoulder arthroplasty. J Shoulder Elbow Surg. 2005;14:575-84.

60. Hacker SA, Boorman RS, Lippitt SB, Matsen FA 3rd. Impaction grafting improves the fit of uncemented humeral arthroplasty. J Shoulder Elbow Surg. 2003;12:431-5.

61. Matsen FA 3rd, lannotti JP, Rockwood CA Jr. Humeral fixation by press-fitting of a tapered metaphyseal stem: a prospective radiographic study. J Bone Joint Surg Am. 2003;85:304-8.

62. Uitenbroek DG. SISA binomial. 1997. http://home.clara.net/sisa/binomial.htm. Accessed 2007 April 11.

63. Carroll RM, Izquierdo R, Vazquez M, Blaine TA, Levine WN, Bigliani LU. Conversion of painful hemiarthroplasty to total shoulder arthroplasty: long-term results. J Shoulder Elbow Surg. 2004;13:599-603.

64. Levine WN, Djurasovic M, Glasson JM, Pollock RG, Flatow EL, Bigliani LU. Hemiarthroplasty for glenohumeral osteoarthritis: results correlated to degree of glenoid wear. J Shoulder Elbow Surg. 1997;6:449-54.

65. Walch G, Boulahia A, Boileau P, Kempf JF. Primary glenohumeral osteoarthritis: clinical and radiographic classification. The Aequalis Group. Acta Orthop Belg. 1998;64 Suppl 2:46-52.

66. Norris BL, Lachiewicz PF. Modern cement technique and the survivorship of total shoulder arthroplasty. Clin Orthop Relat Res. 1996;328:76-85.

67. Sperling JW, Cofield RH, Rowland CM. Neer hemiarthroplasty and Neer total shoulder arthroplasty in patients fifty years old or less. Long-term results. J Bone Joint Surg Am. 1998;80:464-73.

68. Sperling JW, Cofield RH, Rowland CM. Minimum fifteen-year follow-up of Neer hemiarthroplasty and total shoulder arthroplasty in patients aged fifty years or younger. J Shoulder Elbow Surg. 2004;6:604-13.

69. Levy 0, Copeland SA. Cementless surface replacement arthroplasty of the shoulder. 5- to 10-year results with the Copeland mark-2 prosthesis. J Bone Joint Surg Br. 2001;83:213-21.